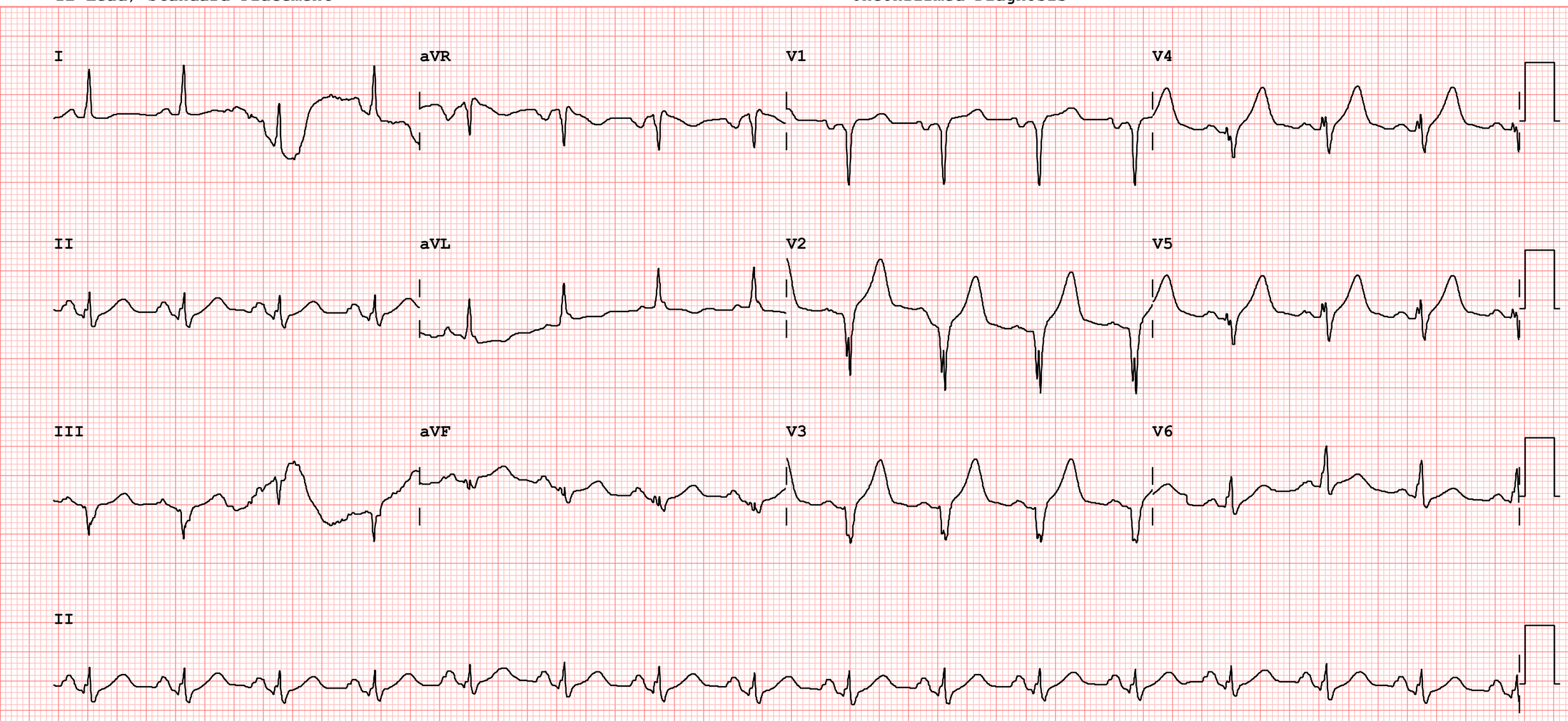
NALLATEEGALA RAJAIAH 16/10/2021 15:23:44

55 Years Male SRINIVASA HEART CENTRE,HNK,WGL.

Rate	92	. SINUS RHYTHM.....normal P axis, V-rate 50- 99
RR	652	. LAE, CONSIDER BIATRIAL ENLARGEMENT.....P>80mS <-.15mV V1&>.25mV limb lds
PR	144	. NONSPECIFIC INTRAVENTRICULAR CONDUCTION DELAY.....QRSd >115mS, not LBBB/RBBB
QRSD	115	. PROBABLE ANTEROSEPTAL INFARCT, RECENT.....Q, ST>0.15mV, T neg, V1-V2
QT	386	. LATERAL LEADS ARE ALSO INVOLVED.....lat Q or ST-T abnormalities
QTcB	478	. BASELINE WANDER IN LEAD(S) V6
QTcF	445	
--AXIS--		
P	51	
QRS	-26	
T	71	

- ABNORMAL ECG -

12 Lead; Standard Placement Unconfirmed Diagnosis



Device: Speed: 25 mm/sec Limb: 10 mm/mV Chest: 10.0 mm/mV F 60~ 0.15-150 Hz 100B CL P?